NAGAPURI KUMARASWAMY 23/05/2021 10:31:21

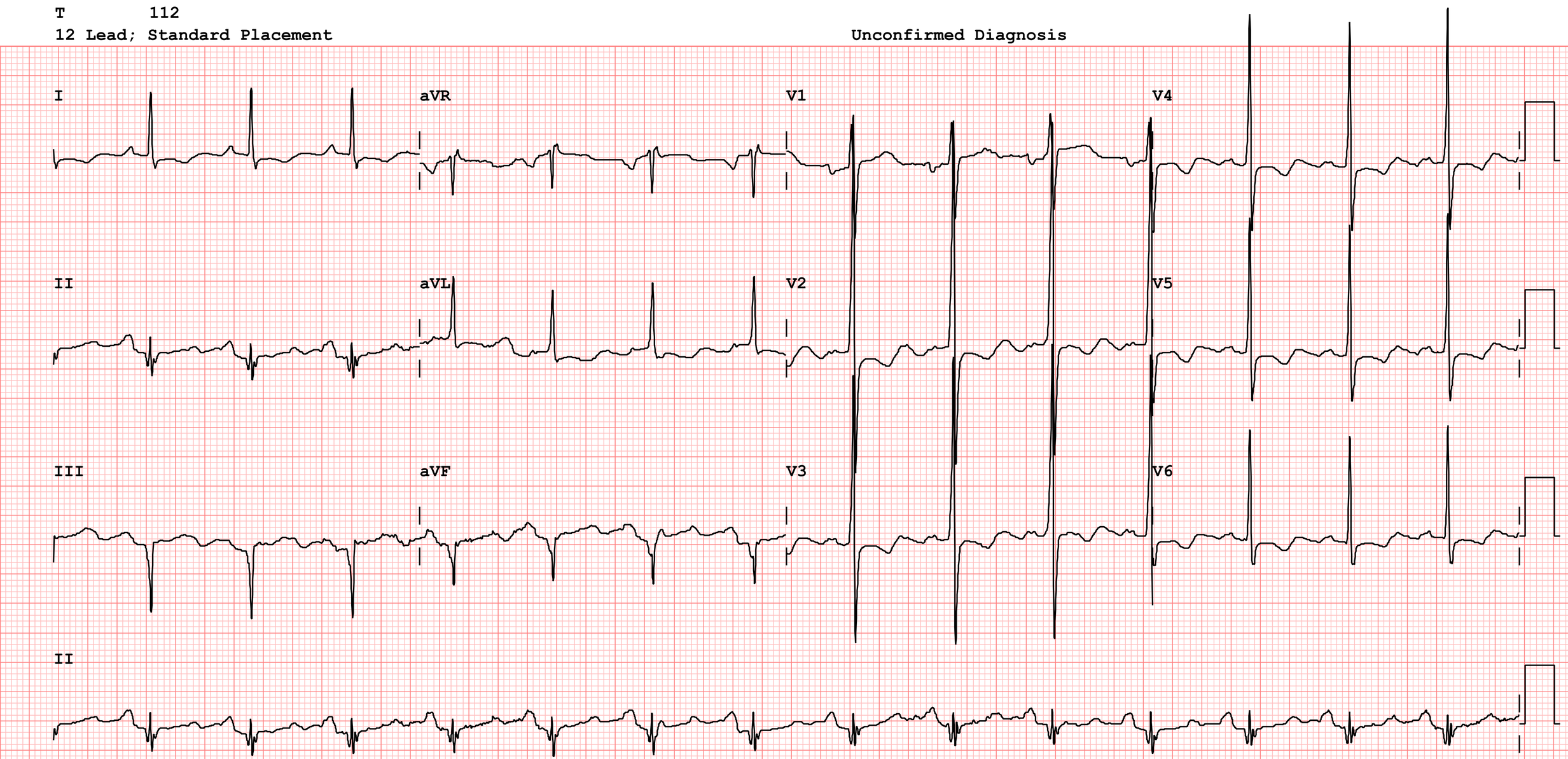
60 Years Male SRINIVASA HEART CENTRE,HNK,WGL.

Rate	88	. SINUS RHYTHM.....normal P axis, V-rate 50- 99
RR	682	. PROBABLE LEFT ATRIAL ENLARGEMENT.....P >50mS, <-0.10mV V1
PR	170	. ABNORMAL R-WAVE PROGRESSION, EARLY TRANSITION.....QRS area>0 in V2
QRSD	90	. LVH WITH SECONDARY REPOLARIZATION ABNORMALITY.....multi-LVH criteria, abnrm ST-T
QT	381	. PROBABLE INFERIOR INFARCT, RECENT.....Q>25mS, ST>0.07mV, T neg, II-aVF
QTcB	461	
QTcF	433	
--AXIS--		
P	51	
QRS	-56	
T	112	

- ABNORMAL ECG -

12 Lead; Standard Placement

Unconfirmed Diagnosis



Device: Speed: 25 mm/sec Limb: 10 mm/mV Chest: 10.0 mm/mV F 60~ 0.15-150 Hz 100B CL P?